MIEMBRO INFERIOR





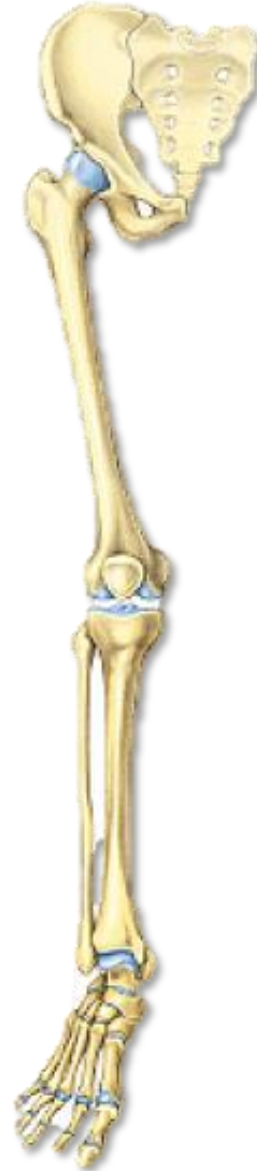

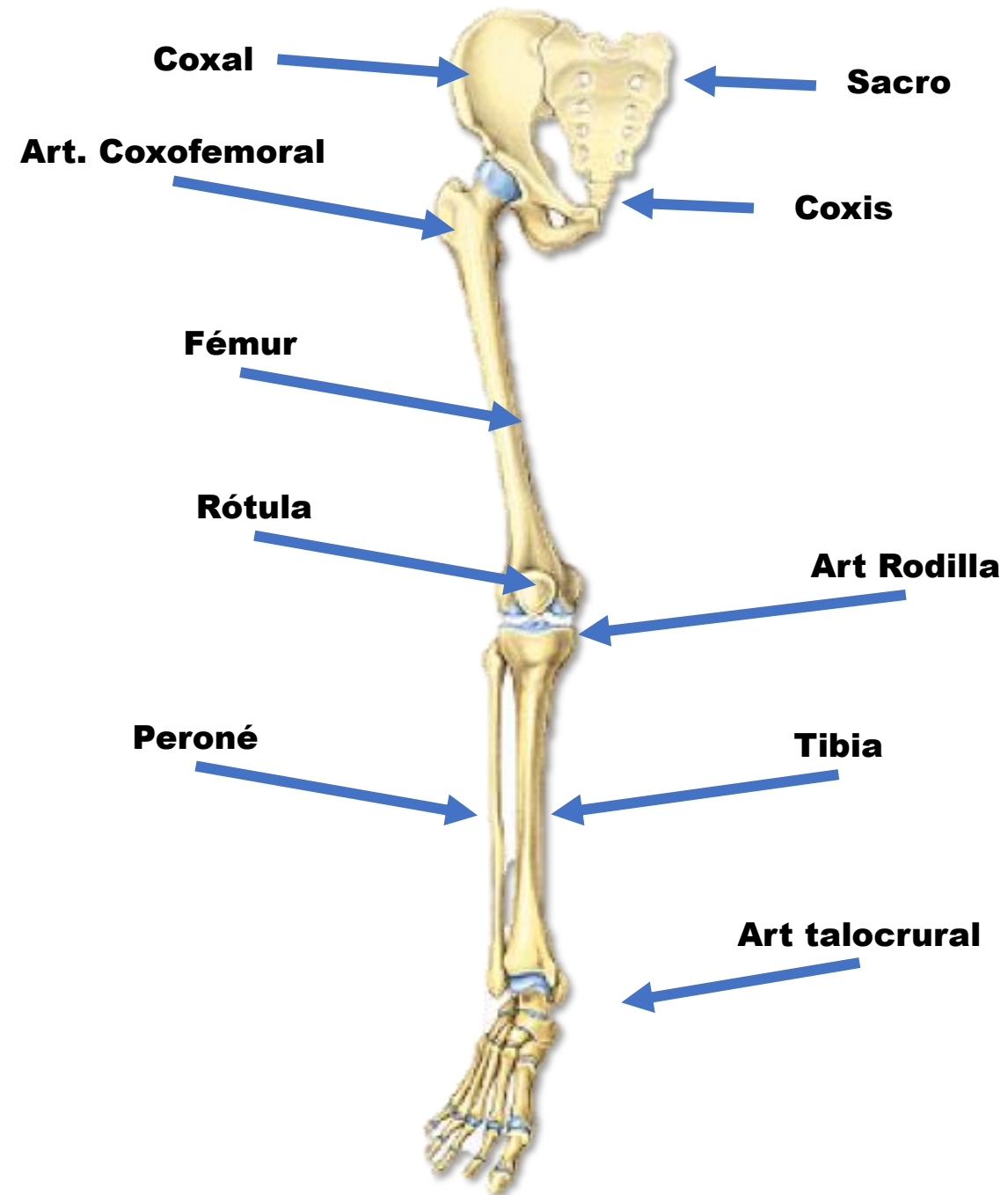

Hueso Coxal



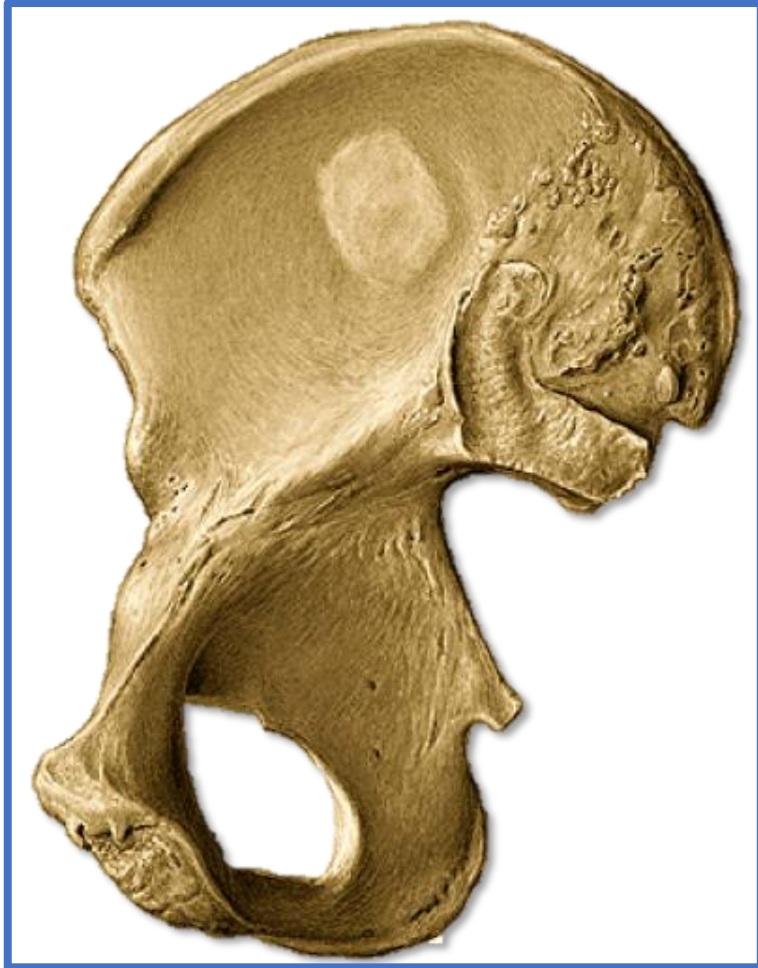

Vista Medial
Cara medial

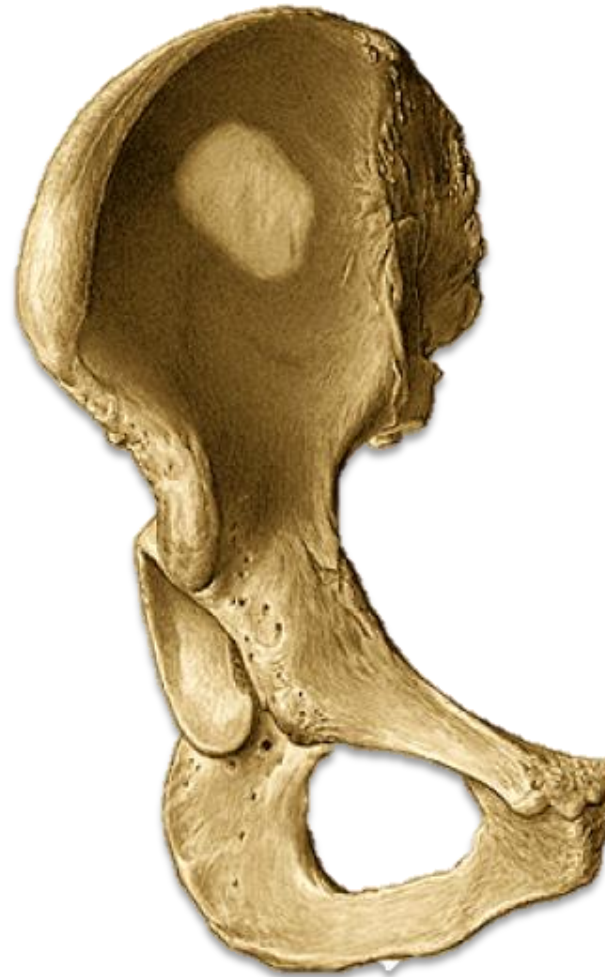

Vista Anterior



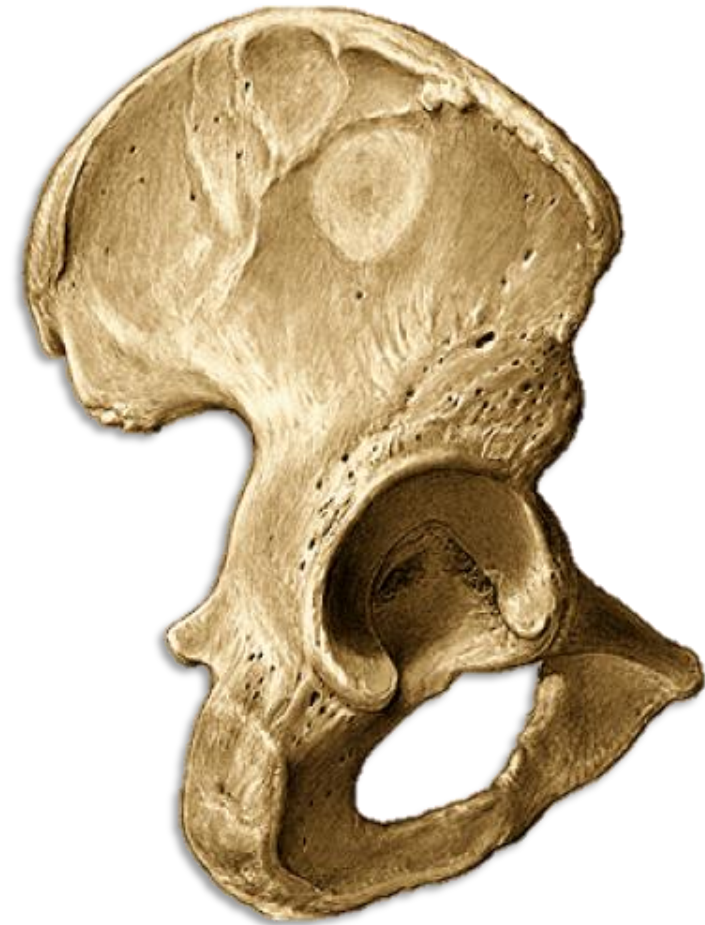

Vista Lateral
Cara Lateral

Hueso Coxal



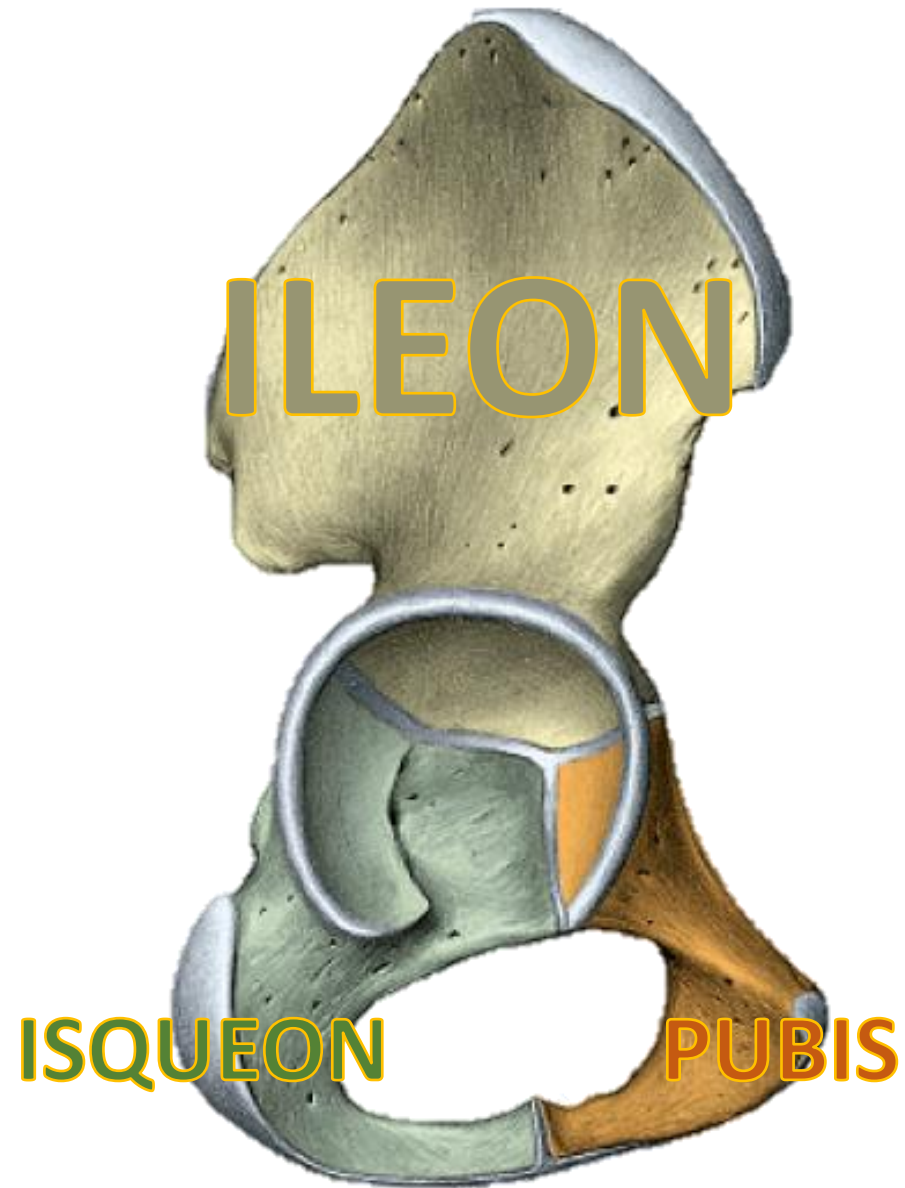

Hueso Coxal

Cara lateral



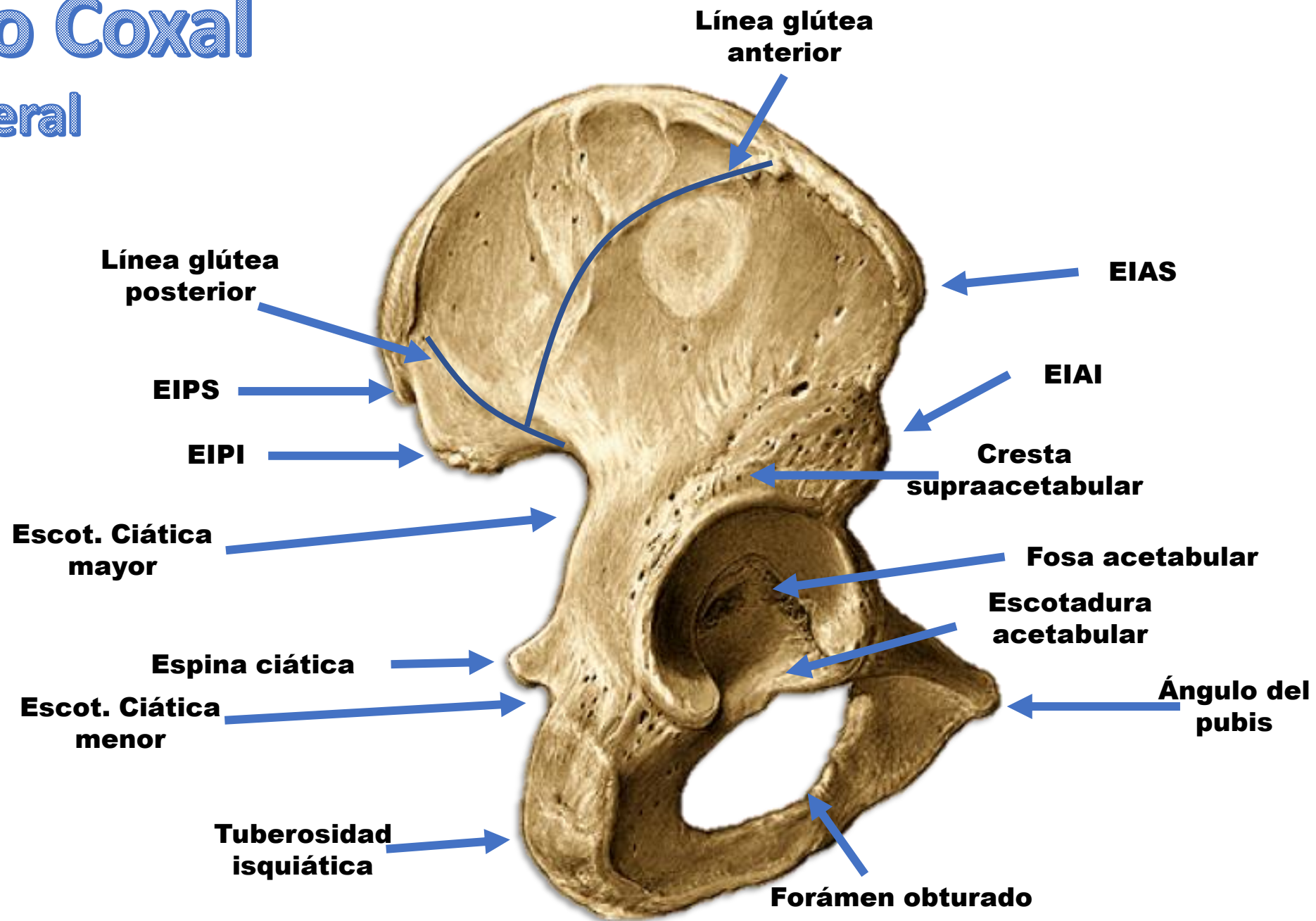

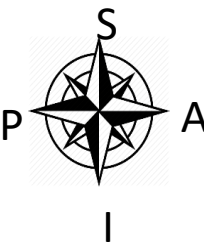

Hueso Coxal

Acetábulo



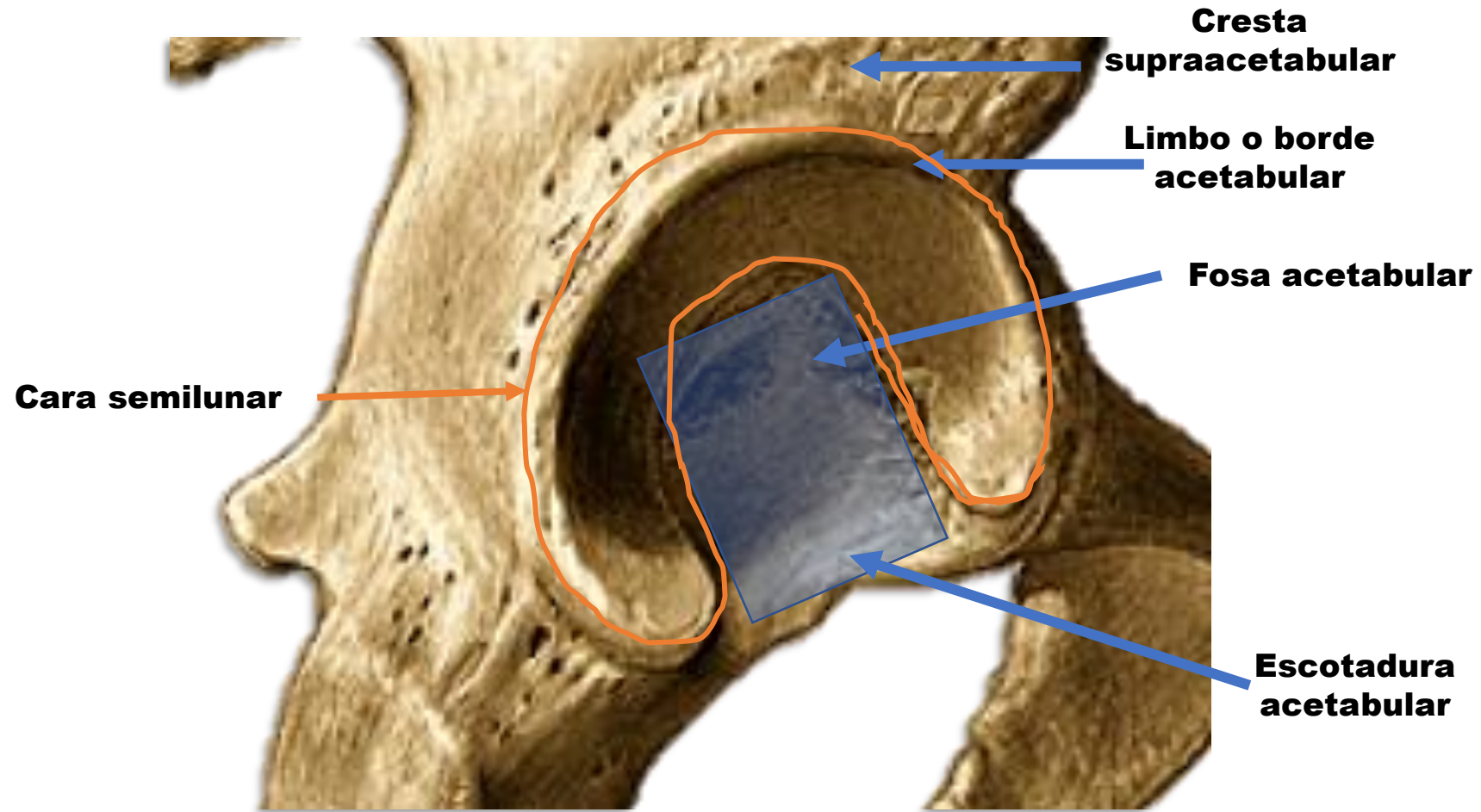

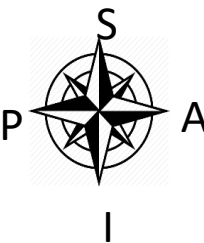

Hueso Coxal

Cara lateral



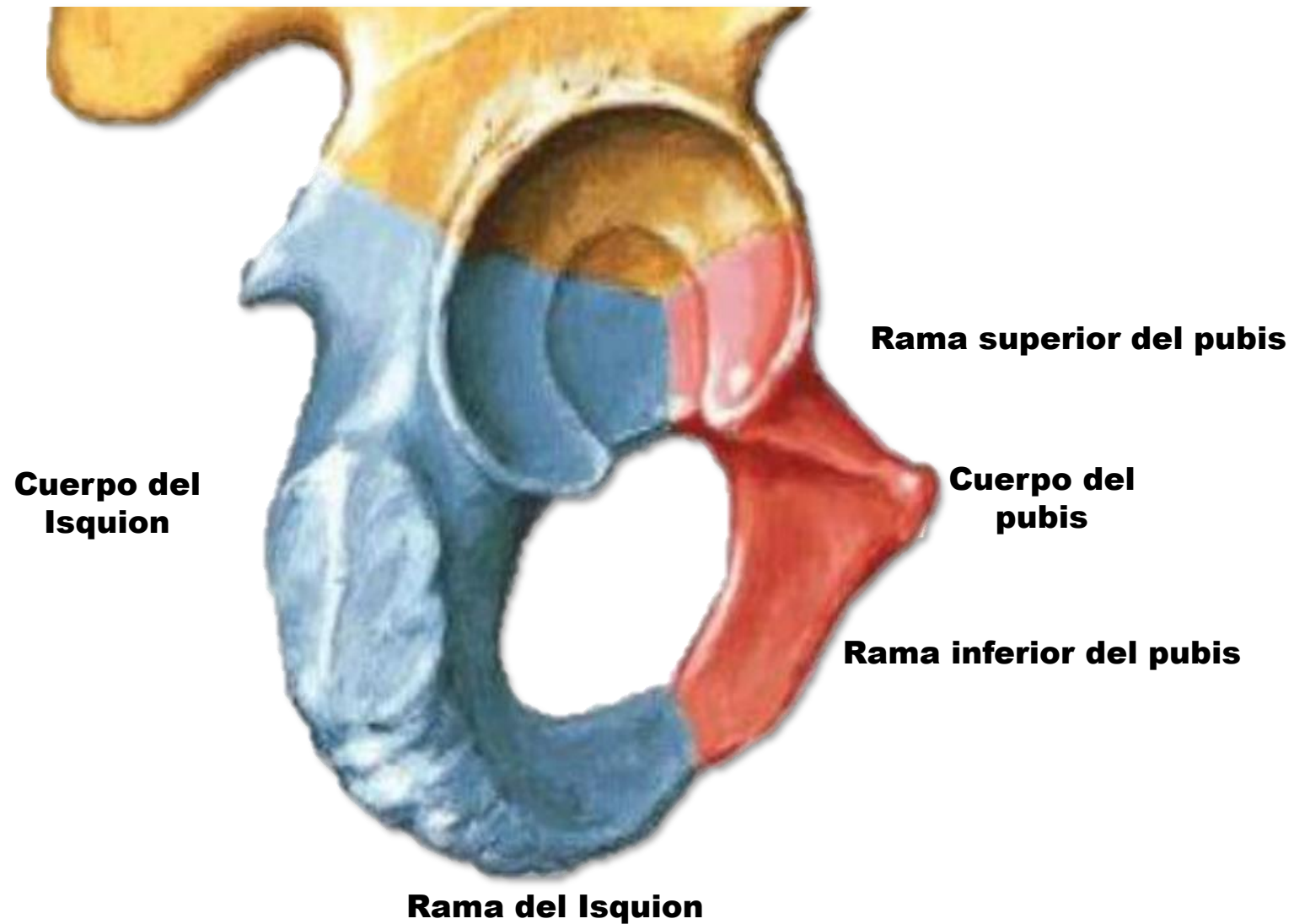

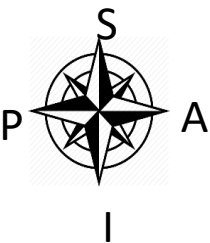

Hueso Coxal

Cara medial

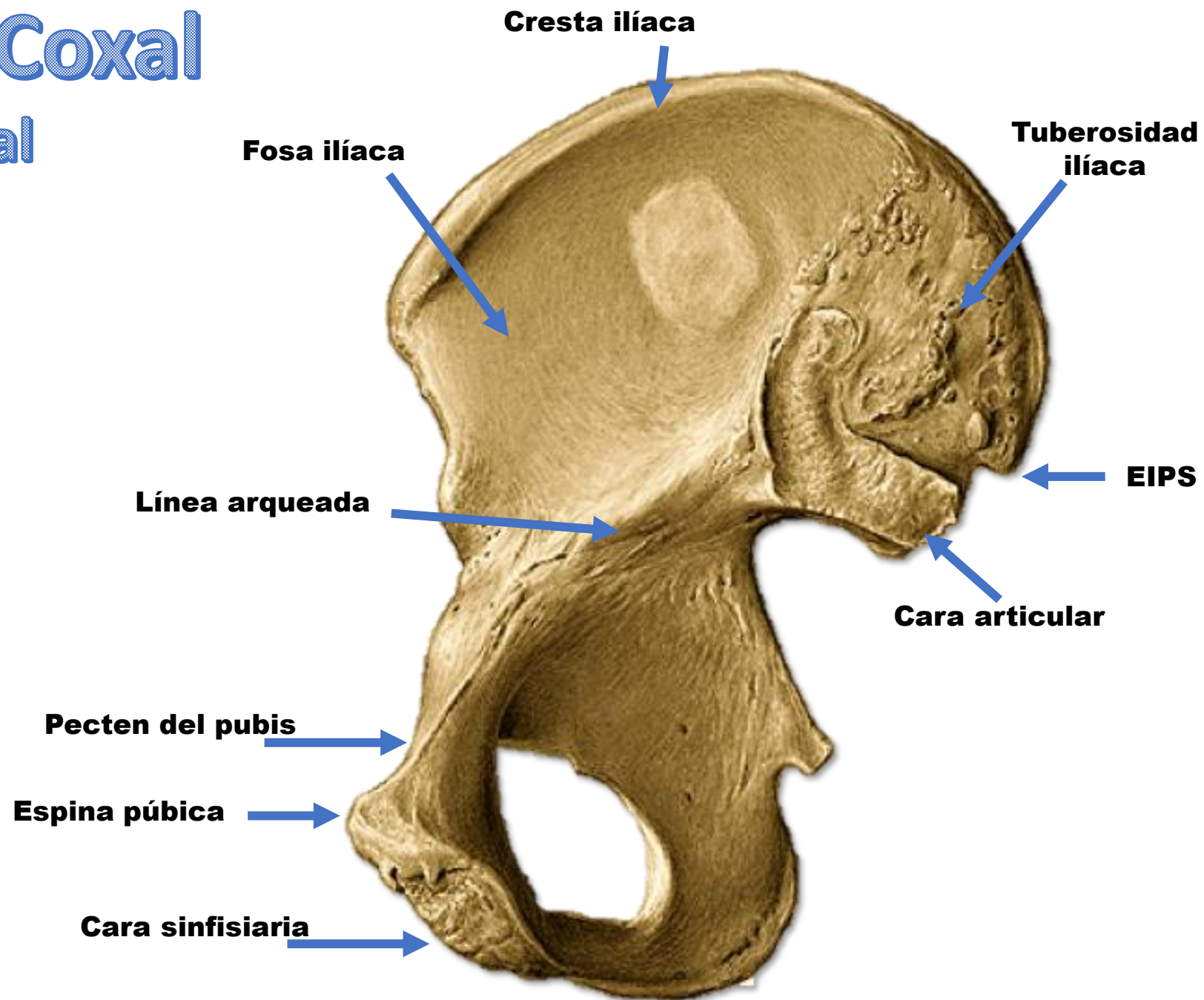

Hueso Coxal

Borde



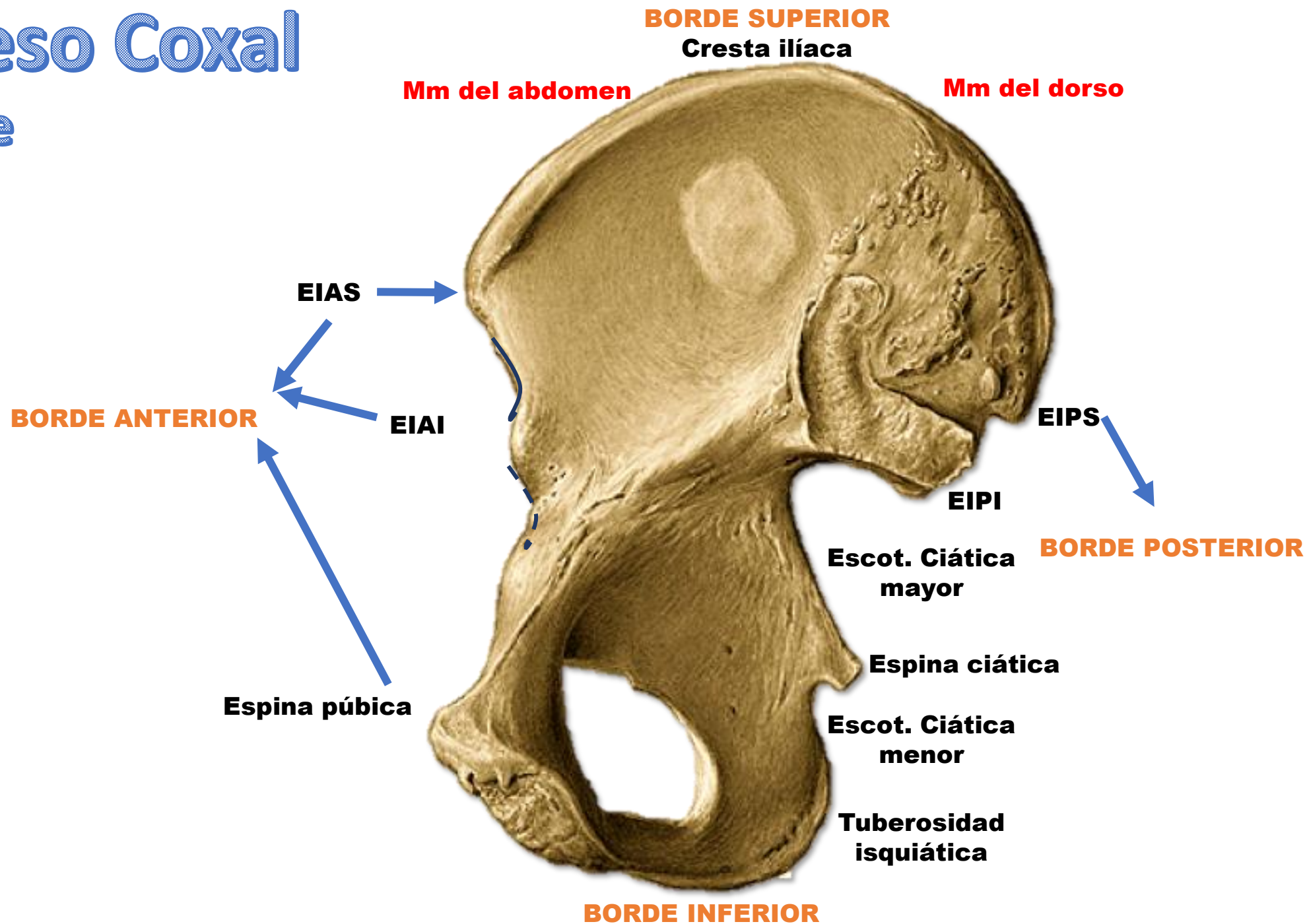

FEMUR



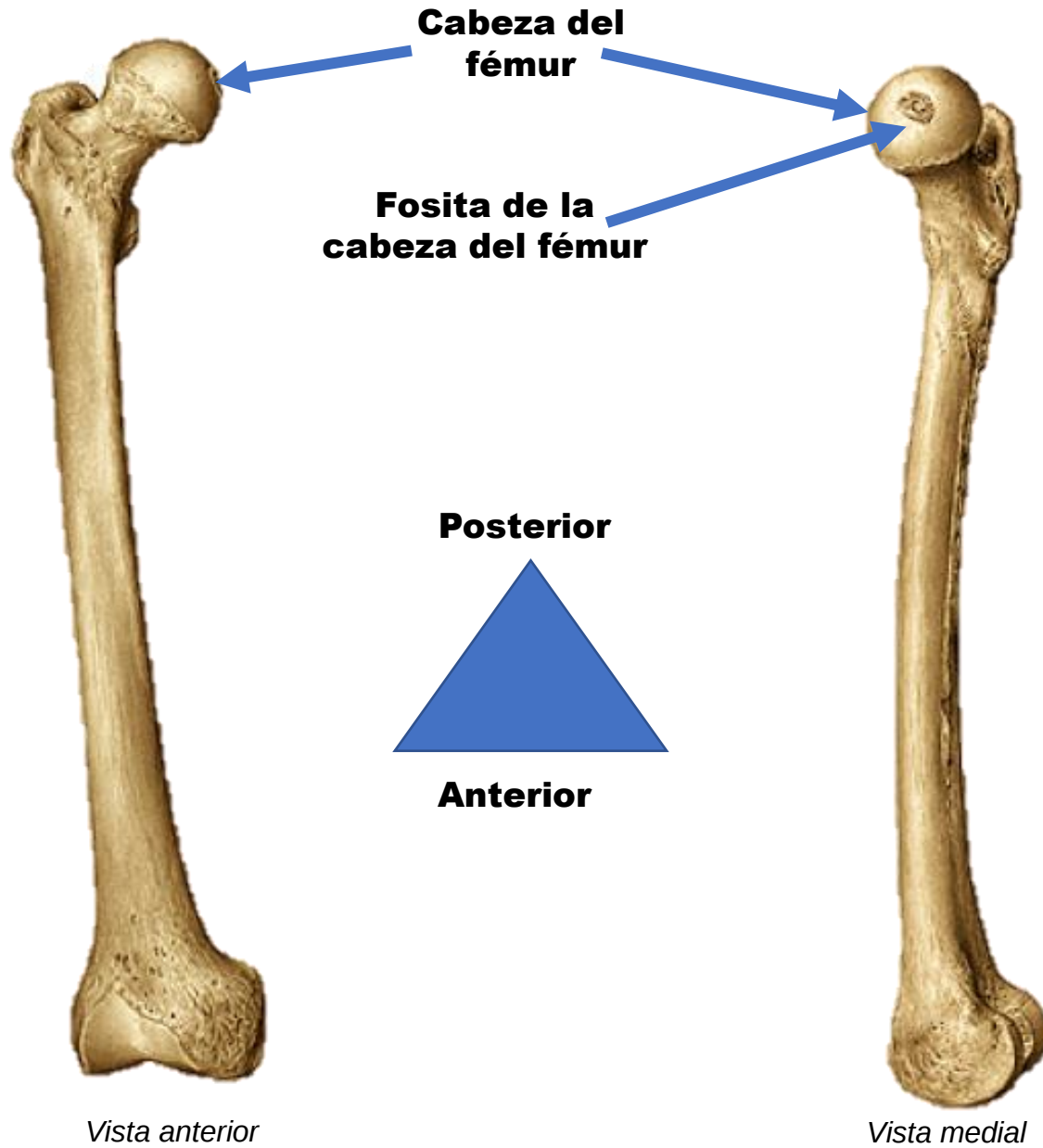

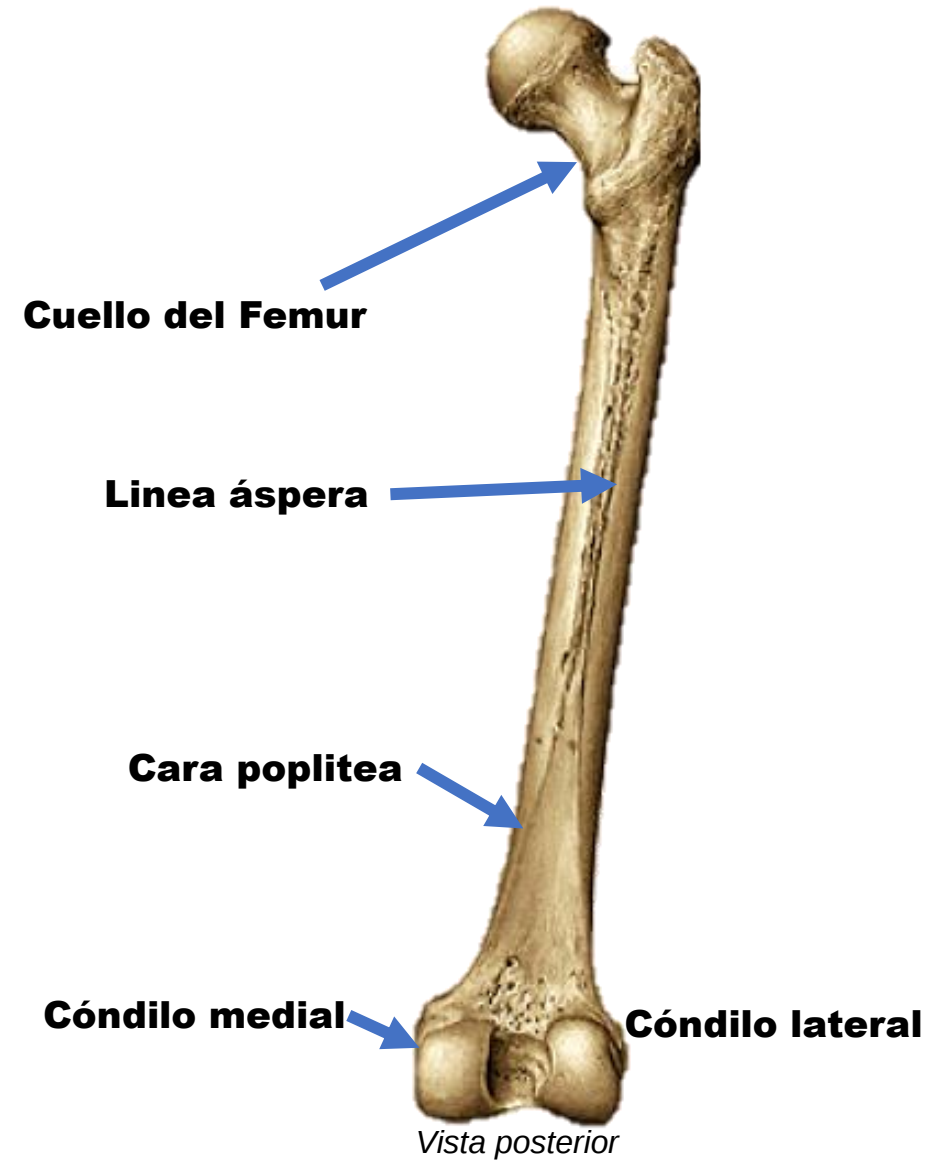

FEMUR

Rama Medial o Cresta del
M. vasto medial



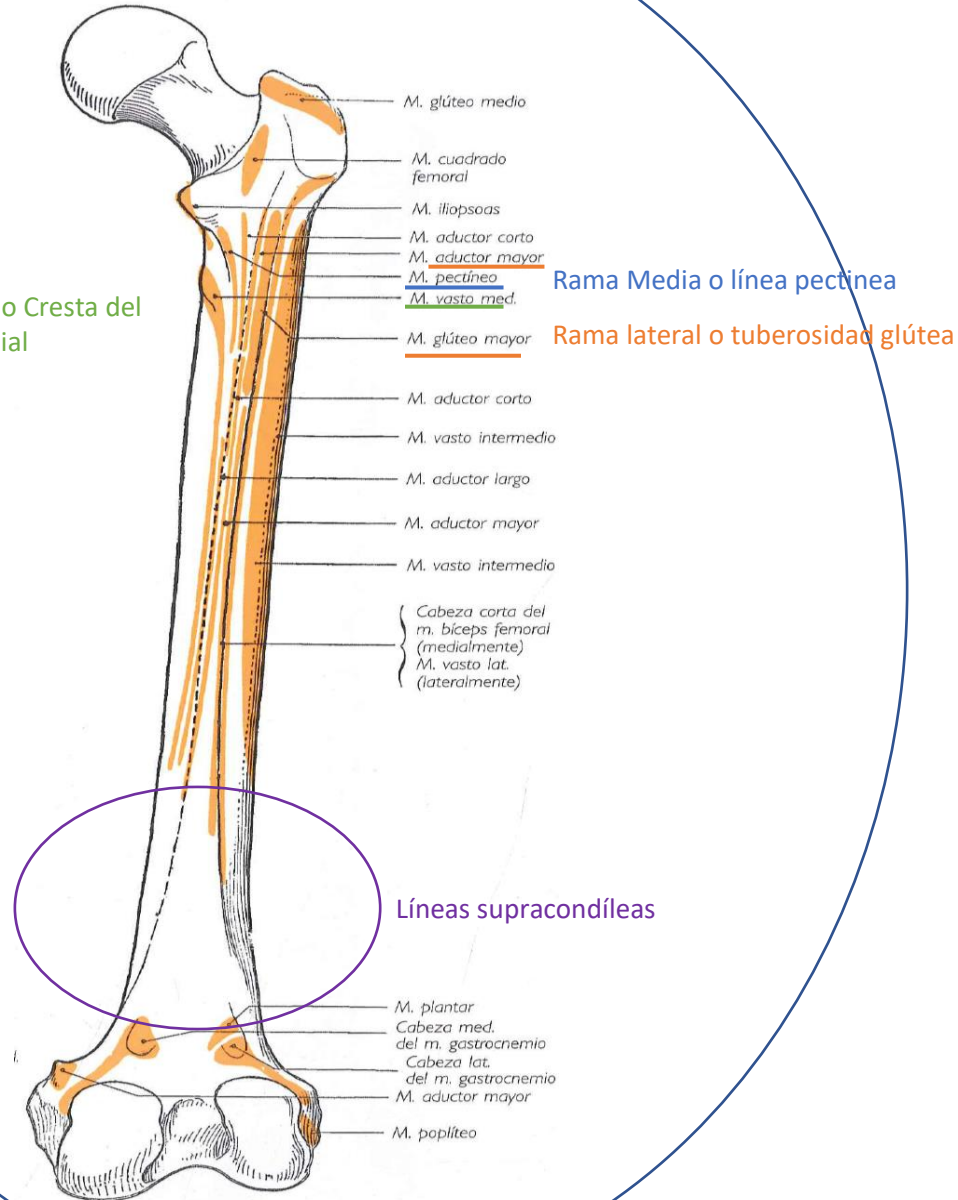

FEMUR

Epífisis proximal



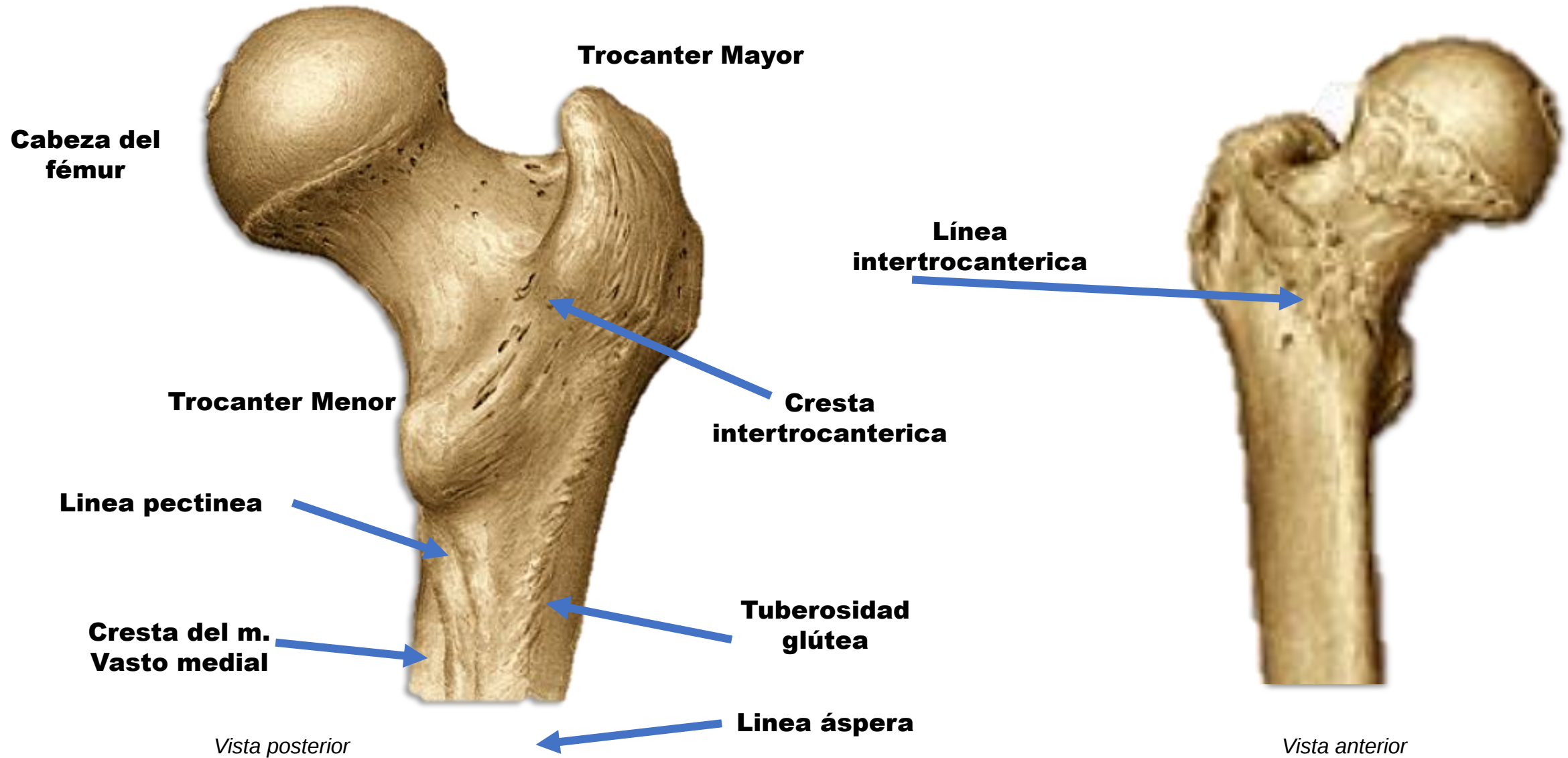

FEMUR

Epífisis distal



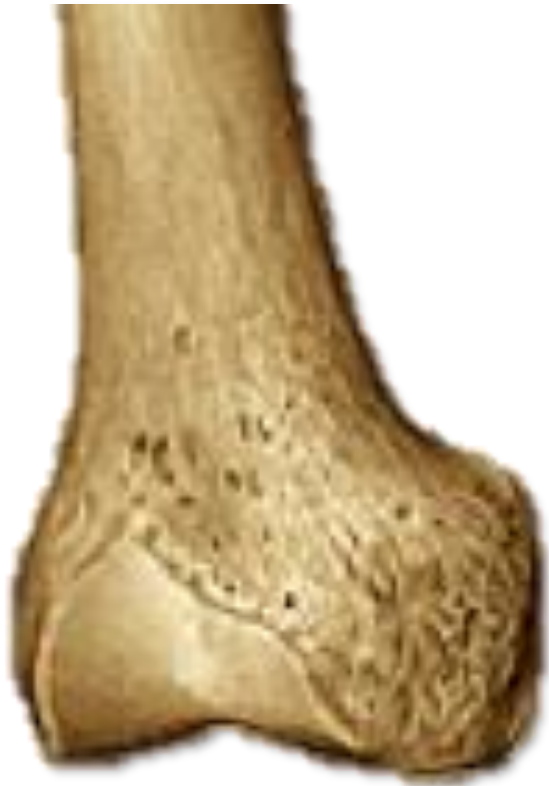

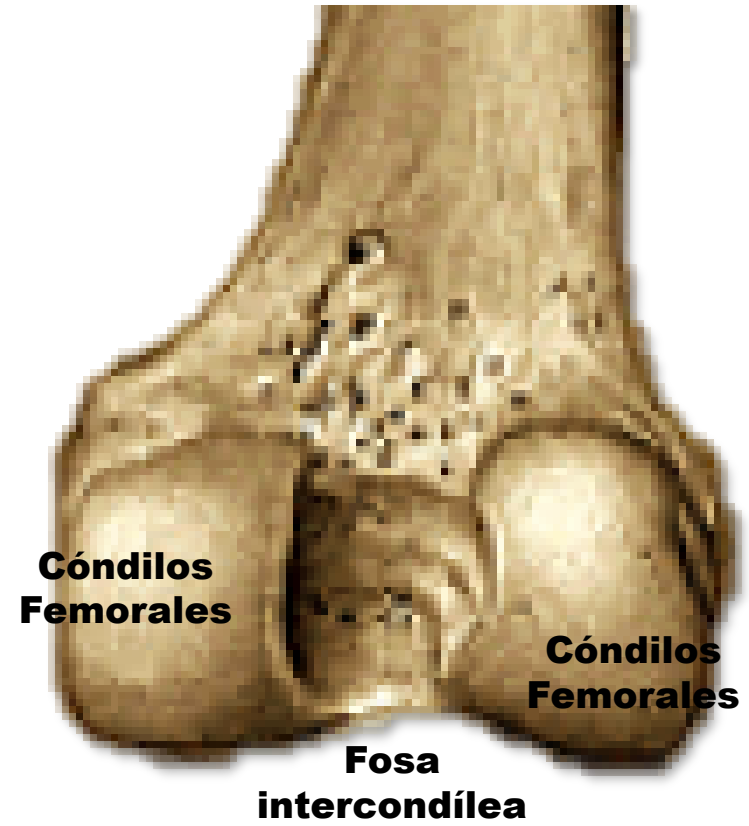

TIBIA

Cóndilo Lateral

Cóndilo Medial

Tuberosidad Tibial

Maléolo medial



Vista anterior



Vista lateral

Linea del m. Sóleo

Cara articular peronea



Vista posterior

TIBIA



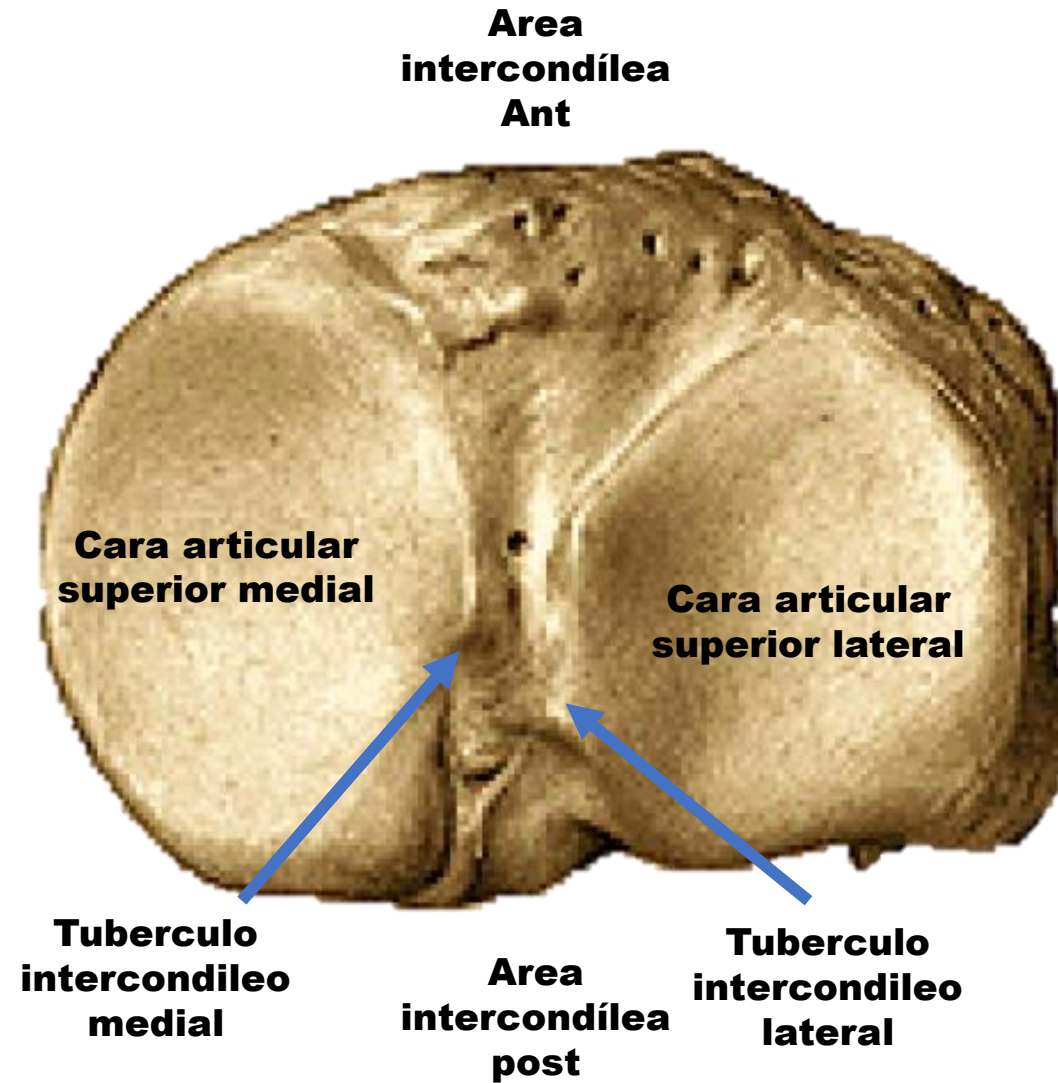

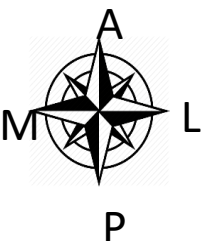

PERONÉ

**Cabeza del
peroné**



Maléolo Lateral

PIE



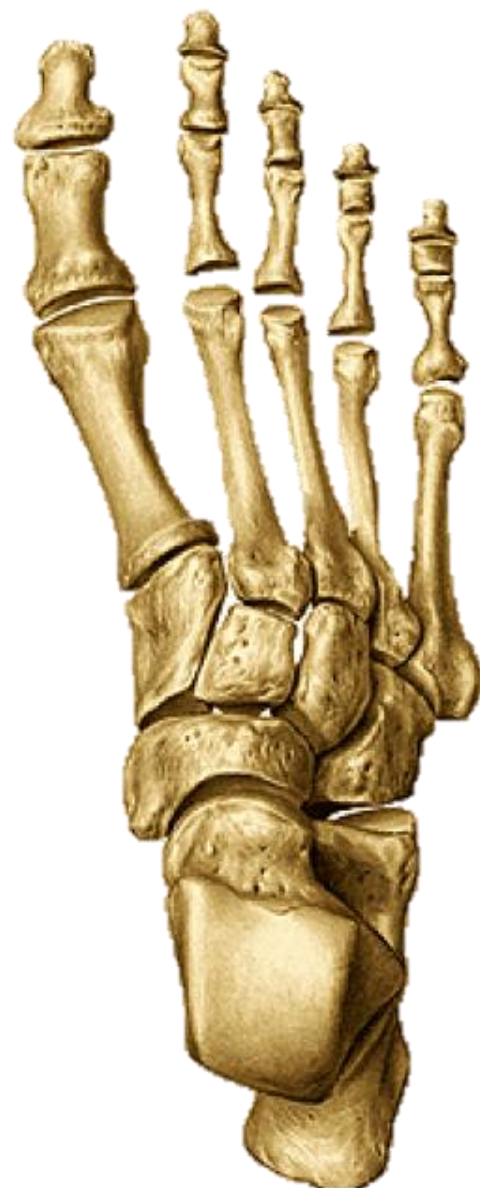

PIE

Huesos del tarso



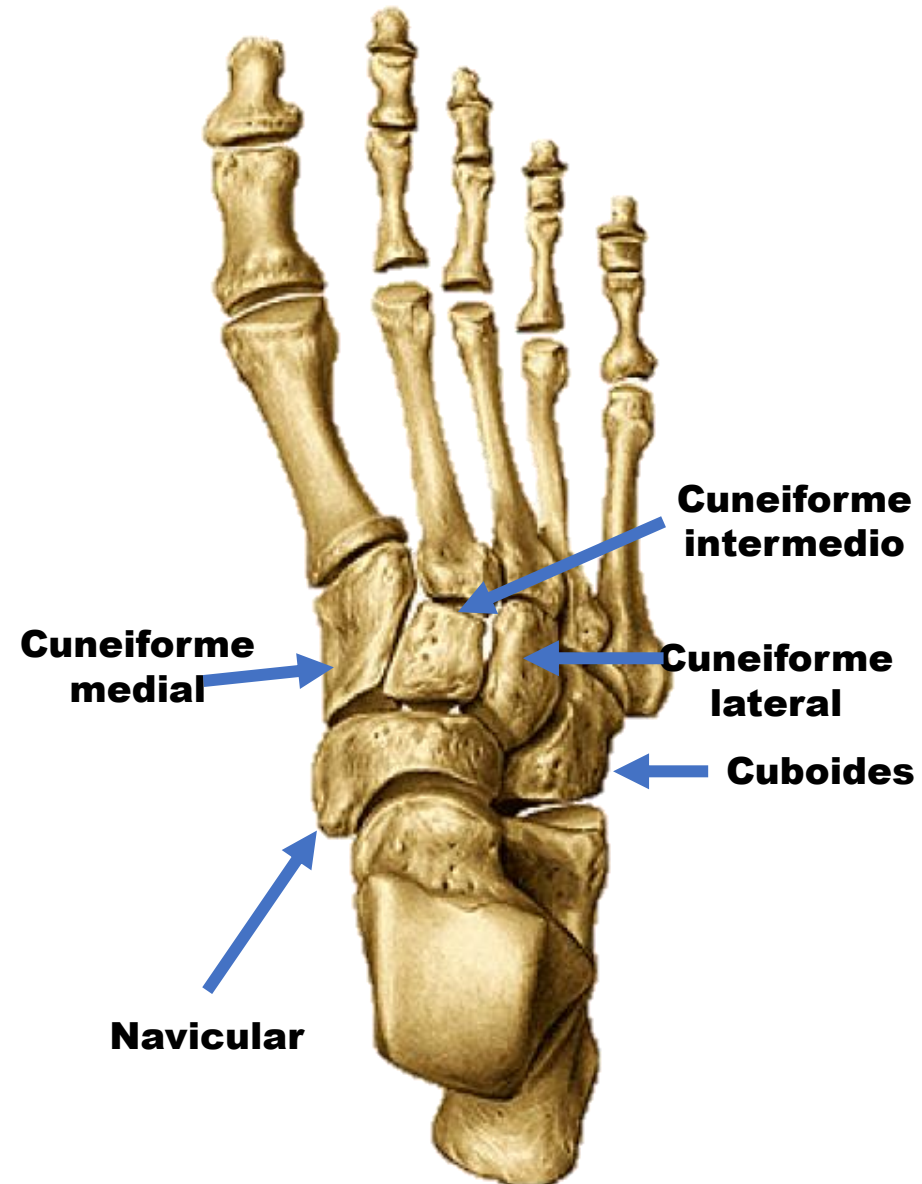

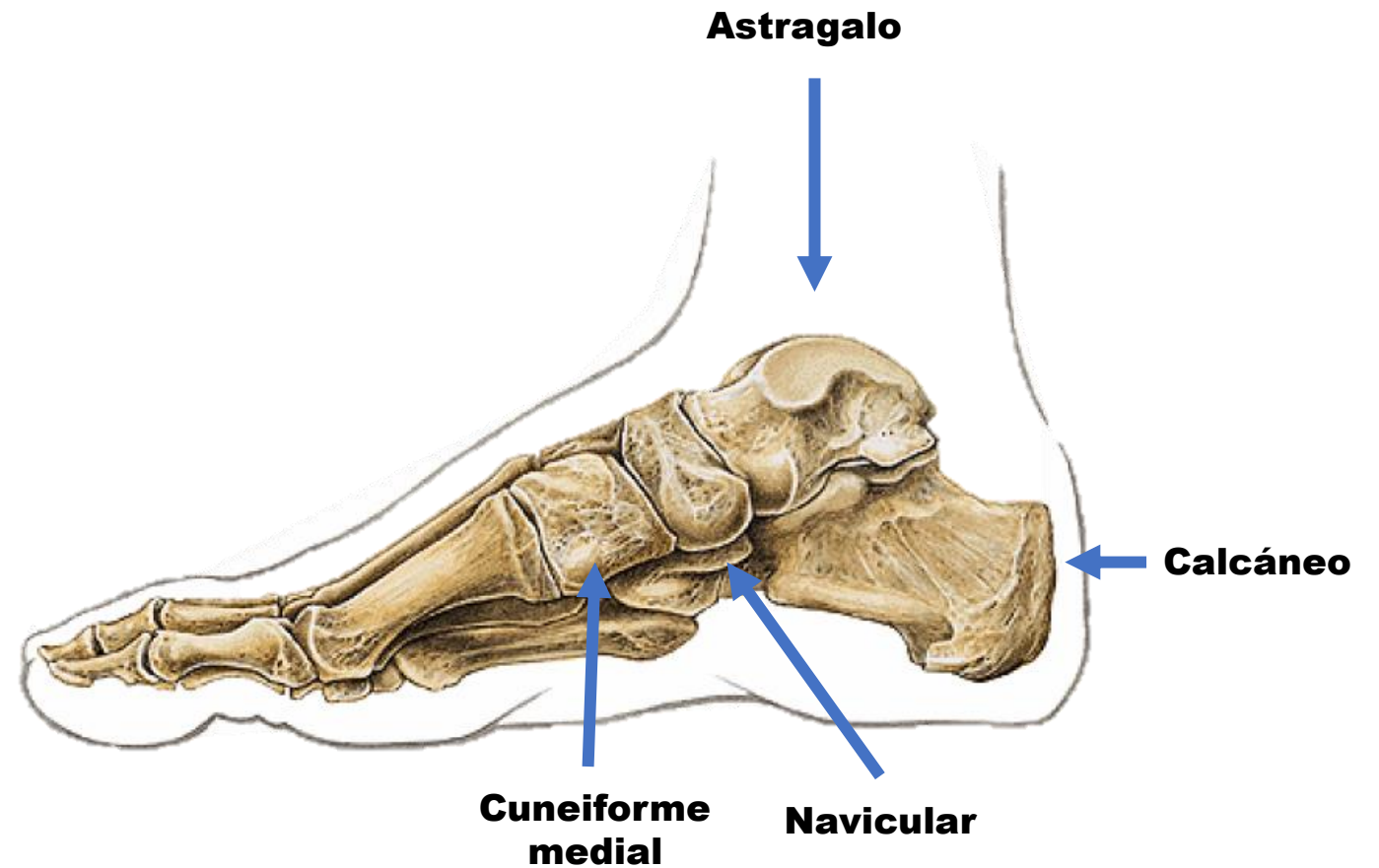

PIE

